

Homework



Skeletal muscle

Nucleus

Striations

Smooth muscle

Intercalated Disk



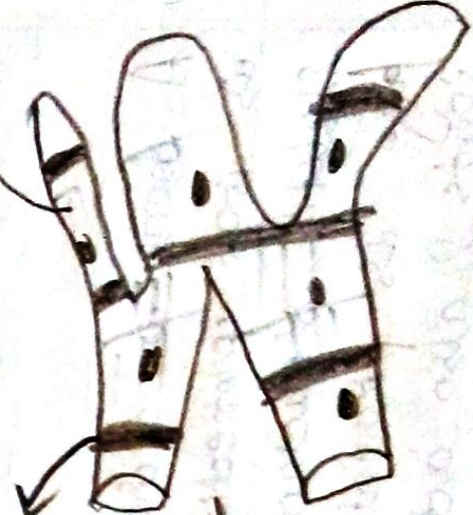

cardiac muscle.



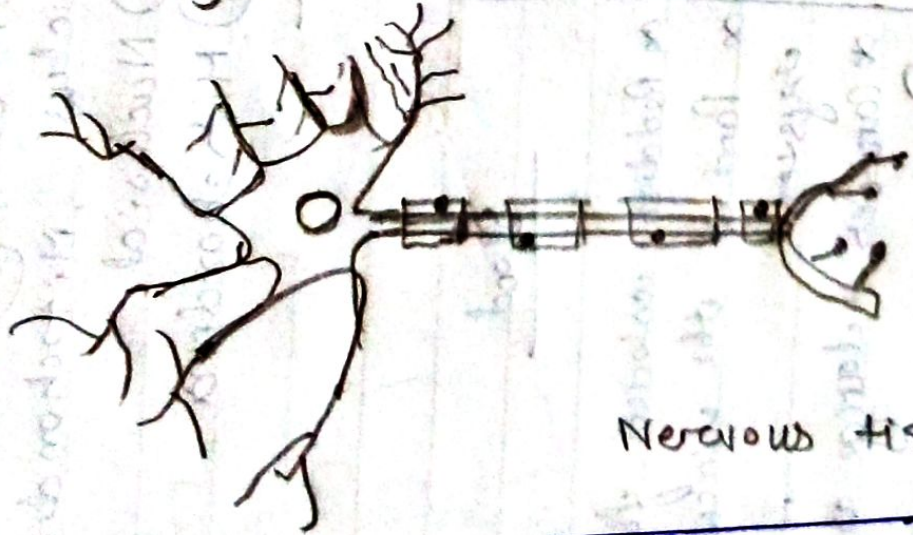

Nervous tissue

2

① Skeletal muscles :-
① Contractility.
② Excitability.

Smooth muscles :-
① No branches.
② No cross striations.

Cardiac muscles :-
① Contract quickly.
② Don't get fatigued.